

Image

# Localized allergic contact dermatitis on skin flap: Unveiling immune privilege in non-immune privileged sites

Neeharika Verma<sup>1</sup>, Shubham Kumar<sup>1</sup>, Yamini Sihag<sup>1</sup>

<sup>1</sup>Department of Dermatology, All India Institute of Medical Science, Jodhpur, Rajasthan, India.

A 31-year-old concrete worker came with complaints of itching and fissuring over their left hand for 10 days. Physical examination revealed a hyperpigmented skin flap covering a palmar aspect of the left thumb and index finger along with thenar eminence with overlying erythema, fine whitish to brownish scales, and multiple fissures which were localized to the skin flap only and were sharply demarcated from adjacent normal skin [Figure 1]. Patch testing was performed using the Indian standard series, which revealed grouped erythematous papules with background erythema (grade 2 positivity) with potassium dichromate and cobalt antigen [Figure 2]. Clinically differential diagnosis of

autonomic denervation dermatitis can be kept in such cases, but absence of sensory or autonomic alteration and positive patch test in this case favors possibility of allergic contact dermatitis. The immune privilege phenomenon is a unique immunological property of certain tissues that exhibit reduced immune response as compared to other tissues in the body.<sup>[1]</sup> Here in this case, the uninvolved skin adjacent to the flap acted as an immune privilege site that basically had a lack of contact allergic response to exposed allergens as compared to the skin flap. This case demonstrates the unique immune privileged phenomenon in non-immune privileged sites.



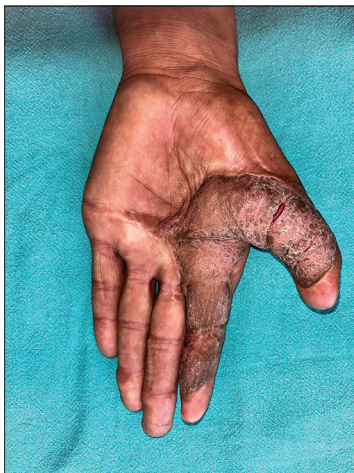

**Figure 1:** Hyperpigmented skin flap with overlying scaling and fissures localized to skin flap with sharp demarcation line from adjacent normal skin.



**Figure 2:** Grouped erythematous papule with background erythema (grade 2 positive patch test) with potassium dichromate and cobalt antigen.

\*Corresponding author: Shubham Kumar, Department of Dermatology, All India Institute of Medical Science, Jodhpur, Rajasthan, India. shubhamrajputaiims15@gmail.com

Received: 05 April 2024; Accepted: 22 May 2024 Epub Ahead of Print: 02 July 2024 Published: XXXXXX DOI: 10.25259/IJSA\_23\_2024

This is an open-access article distributed under the terms of the Creative Commons Attribution-Non Commercial-Share Alike 4.0 License, which allows others to remix, transform, and build upon the work non-commercially, as long as the author is credited and the new creations are licensed under the identical terms. ©2024 Published by Scientific Scholar on behalf of Indian Journal of Skin Allergy

### **Ethical approval**

The Institutional Review Board approval is not required.

### **Declaration of patient consent**

The authors certify that they have obtained all appropriate patient consent.

### **Financial support and sponsorship**

Nil.

### **Conflicts of interest**

There are no conflicts of interest.

### **Use of artificial intelligence (AI)-assisted technology for manuscript preparation**

The authors confirm that there was no use of artificial intelligence (AI)-assisted technology for assisting in the writing or editing of the manuscript and no images were manipulated using AI.

### **REFERENCES**

1. Forrester JV, Xu H, Lambe T, Cornall R. Immune privilege or privileged immunity? *Mucosal Immunol* 2008;1:372-81.

**How to cite this article:** Verma N, Kumar S, Sihag Y. Localized allergic contact dermatitis on skin flap: Unveiling immune privilege in non-immune privileged sites. *Indian J Skin Allergy*. doi: 10.25259/IJSA\_23\_2024